

CANCER

Aberrant p16^{INK4A} and DPC4/Smad4 expression in intraductal papillary mucinous tumours of the pancreas is associated with invasive ductal adenocarcinoma

A V Biankin, S A Biankin, J G Kench, A L Morey, C-S Lee, D R Head, R P Eckstein, T B Hugh, S M Henshall, R L Sutherland

Gut 2002;50:861–868

Background and aims: Intraductal papillary mucinous tumours (IPMT) of the pancreas constitute a unique pathological entity with an overall incidence of associated invasive malignancy of 20%. The malignant potential of an individual IPMT cannot be accurately predicted. Preoperative estimation of the risk of associated invasive malignancy with IPMT would be of significant clinical benefit. As aberrations in cell cycle regulatory genes are associated with the progression of precursor pancreatic ductal lesions to invasive adenocarcinoma, we examined expression of key cell cycle regulatory genes in the cyclin D1/retinoblastoma pathway and the transforming growth factor β /Smad4 signalling pathway in a cohort of patients with surgically resected IPMT.

Methods: Sections of formalin fixed paraffin embedded pancreatic tissue from a cohort of 18 patients with IPMT were examined using immunohistochemistry for protein expression of cell cycle regulatory genes p16^{INK4A}, p21^{CIP1}, p27^{KIP1}, cyclin D1, pRb, and p53, as well as the cell signalling molecule Smad4. A comparison of expression levels was made between adenoma/borderline IPMT (10 patients) and intraductal papillary mucinous carcinoma (IPMC) (eight patients, four of whom harboured invasive carcinoma). Statistical analysis was performed using the χ^2 and Fisher's exact tests.

Results: Aberrant expression of the proteins examined increased in frequency from adenoma/borderline IPMT to IPMC. Specifically, there was a significantly greater incidence of loss of p16^{INK4A} expression in IPMC: 8/8 lesions (100%) compared with 1/10 (10%) adenoma/borderline IPMT ($p < 0.001$). Similarly, loss of Smad4 expression was associated with IPMC: 3/8 (38%) versus adenoma/borderline IPMT 0/10 ($p < 0.03$). Loss of Smad4 expression within the IPMT was the best marker for the presence of invasive carcinoma ($p < 0.001$).

Conclusions: These data indicate that loss of p16^{INK4A} and Smad4 expression occur more frequently in IPMC alone, or with associated invasive carcinoma, compared with adenoma/borderline IPMT. Aberrant protein expression of these cell cycle regulatory genes in IPMT and pancreatic intraepithelial neoplasia in the current model of pancreatic cancer progression suggest similarities in their development and may also represent the subsequent risk of invasive carcinoma.

See end of article for authors' affiliations

Correspondence to:
R L Sutherland, Cancer Research Program, Garvan Institute of Medical Research, 384 Victoria St Darlinghurst, NSW 2010 Australia;
r.sutherland@garvan.org.au

Accepted for publication
7 August 2001

Intraductal papillary mucinous tumours (IPMT) of the pancreas are a distinct group of lesions that arise within pancreatic ducts. The overall incidence of invasive carcinoma associated with an IPMT is 10–20%.¹ There are no effective means of determining preoperatively the presence or risk of invasive carcinoma associated with IPMT.^{1,2} As patients with IPMT commonly have significant comorbidities, identifying the risk of invasive malignancy preoperatively for an individual patient with IPMT would optimise treatment for those at high risk for invasive carcinoma while avoiding radical treatment in those in whom it may not be necessary. Attempts have been made to identify preoperatively invasive carcinoma in the presence of IPMT using computed tomographic appearances,³ magnetic resonance imaging,⁴ and endoscopic retrograde cholangiopancreatography (ERCP)⁵ but these techniques lack sufficient accuracy.

The World Health Organisation (WHO) has defined IPMT as an intraductal papillary growth of neoplastic columnar cells producing mucin. IPMT are subdivided into three groups based on increasing nuclear atypia and mitotic rate: adenoma (no significant atypia and mitoses almost absent), borderline (more irregularly structured papillae, frequent mitoses and moderate dysplasia consisting of some nuclear pleomorphism, and occasional distinct nucleoli), and intraductal papillary mucinous carcinoma (IPMC, severe epithelial dysplasia with irregular epithelial budding and bridging).

According to the absence or presence of neoplastic glandular structures invading the pancreatic tissue surrounding the involved ducts, IPMC are separated into invasive and non-invasive types.⁶ Differences in clinical and histological characteristics have resulted in IPMT also being classified according to their distribution within the pancreas, differentiating main duct tumours from branch duct tumours.^{7–10}

Evidence supporting IPMT as precursor lesions of invasive carcinoma is limited. IPMT share similar clinicopathological characteristics with pancreatic ductal adenocarcinoma including sex and age distribution and location within the pancreas. In addition, previous studies have identified similarities in the expression of some oncogenes and tumour suppressor genes in IPMT and invasive ductal adenocarcinoma. In particular, activating *K-ras* mutations,¹¹ p53 protein accumulation,^{11,12} *c-erbB-2* overexpression, and oncofetal antigens such as CEA, CA19-9, and DUPAN-2¹³ have been identified in a similar proportion of IPMT and invasive carcinomas. Chromosomal

Abbreviations: IPMT, intraductal papillary mucinous tumour; IPMC, intraductal papillary mucinous carcinoma; ERCP, endoscopic retrograde cholangiopancreatography; TGF- β , transforming growth factor β ; Cdk, cyclin dependent kinase; pRb, retinoblastoma protein; PanIN, pancreatic intraepithelial neoplasia.

Table 1 Cell line controls for immunohistochemistry

Gene	Positive controls			Negative controls		
	Cell line	Status	Reference	Cell line	Status	Reference
p16 ^{INK4A}	MDAMB 157	Overexpressed	35	MDAMB 231	Deleted	35
DPC4/Smad4	Hep G2	Wild-type	37	MDAMB 468	Deleted	23
p53	DU 145	Mutated	34	PC 3	Not expressed	34
p21 ^{CIP1}	HMEC 184	Moderate expression	36	BT 549	Very low expression	35
p27 ^{KIP1}	BT 474	Overexpressed	35	HMEC 184	Weak expression	36
Cyclin D1	MCF 7	High expression	35	HBL 100	Low expression	35
pRb	MCF 7	Wild-type	35	MDAMB 468	Mutated	35

Table 2 Demographic, histopathological data, and aberrant protein expression in 18 patients with IPMT

Case	Sex/Age	Histopathology	Distribution	Margins	Outcome	p53	p16	Smad4	Cyclin D1	p21	p27	pRb
1	F/65	Adenoma	MDT	Clear	NED 21 months							
2	M/65	Borderline	MDT	Clear	NED 7 months							
3	M/85	Borderline	MDT	Clear	NED 4 months							
4	M/63	Borderline	MDT+BDT	Involved IPMT	NED 40 months					•		•
5	F/60	Borderline	MDT	Clear	NED 11 months					•		
6	M/68	Borderline	MDT+BDT	Clear	NED 31 months				•			
7	M/65	Borderline	BDT	Involved IPMT	NED 20 months				•			•
8	M/66	Borderline	MDT	Clear	NED 22 months	•						•
9	F/68	Borderline	MDT+BDT	Clear	NED 32 months	•			•			
10	M/80	Borderline	MDT	Clear	NED 78 months	•	•		•			
11	M/47	IPMC	MDT	Clear	NED 4 months	•	•					
12	M/72	IPMC	MDT+BDT	Clear	NED 23 months	•	•					
13	M/54	IPMC	MDT+BDT	Involved IPMC	NED 11 months	•	•		•			
14	M/61	IPMC	MDT	Clear	NED 78 months	•	•		•			•
15	M/50	IPMC+invasion (mucinus non-cystic)	BDT	Involved invasive carcinoma	Recurrence 10 months		•					•
16	F/71	IPMC+invasion (tubular)	MDT	Clear	Deceased 9 months	•	•	•	•			•
17	M/79	IPMC+invasion (tubular)	MDT	Involved invasive carcinoma	Deceased 21 months	•	•	•	•			•
18	F/56	IPMC+invasion (tubular)	MDT	Involved invasive carcinoma	Deceased 19 months	•	•	•	•			•

MDT, main duct tumour; BDT, branch duct tumour; IPMT, intraductal papillary mucinous tumour; IPMC, intraductal papillary mucinous carcinoma; NED, no evidence of disease.
• Aberrant expression.

aberrations associated with IPMT and invasive carcinoma of the pancreas also share a similar profile.¹⁴ Heterogeneity of allelic loss within IPMT lesions has been identified¹⁴ suggesting progression within the IPMT. Studies comparing the proliferative indices of IPMT with normal ductal cells and invasive cancer, using immunohistochemistry for Ki-67 and PCNA, have reported a progressive increase from histologically benign IPMT to borderline lesions, to IPMC, and through to invasive carcinoma.¹²

Dysregulation of the normal cell cycle regulatory machinery is integral to the neoplastic process and there is compelling evidence implicating loss of cell cycle control in the development and progression of most human cancers.¹⁵ Abnormalities in the retinoblastoma pathway that controls G₁ to S phase progression in the cell cycle and the transforming growth factor β (TGF- β) signalling pathway occur at high frequencies in pancreatic ductal adenocarcinomas.¹⁶ The tumour suppressor gene INK4A maps to chromosome 9p21 and encodes the cyclin dependent kinase (Cdk) inhibitor p16^{INK4A}, a key regulator of cell cycle progression at the G₁/S phase transition point.¹⁷ p16^{INK4A} binds to Cdk4 and Cdk6 to inhibit their catalytic activity leading to reduced phosphorylation of the retinoblastoma protein (pRb) and hence G₁ cell cycle arrest.¹⁷ p16^{INK4A} is frequently inactivated in human cancer,¹⁷ and in pancreatic cancer p16^{INK4A} is inactivated in more than 90% of ductal adenocarcinomas.¹⁸ The mechanisms of p16^{INK4A} inactivation include homozygous deletion, mutation, and promoter methylation.¹⁹ Mutations of the tumour suppressor gene p53

occur in approximately half of all human malignancies.²⁰ Inactivation of p53 has been consistently reported in 50–75% of pancreatic carcinomas.¹⁸ p53 protein has many biological functions, including regulation of programmed cell death and inhibition of cell proliferation by increasing intracellular levels of p21^{CIP1}.²⁰ The Cdk inhibitors p21^{CIP1} and p27^{KIP1} also act to prevent pRb phosphorylation by binding and inhibiting cyclin E/Cdk2 enzyme complexes.¹⁵ Cyclin D1 overexpression occurs in 68% of pancreatic cancers and is associated with a poor prognosis.²¹

The TGF- β growth inhibitory pathway signals through Smad proteins 1–8. Characterisation of Smad functions has defined three groups: receptor regulated Smads (Smad1, 2, 3, 5, and 8), common partner Smad (Smad4), and inhibitory Smads (Smad6 and 7).²² Normally, ligand induced TGF- β receptor activation results in the formation of heterodimeric complexes of Smad3 with Smad4 leading to the translocation of these complexes into the nucleus where Smad4 activates transcription of cell cycle inhibitory factors, particularly p21^{CIP1}.²³ Homozygous deletion or mutation of *DPC4*, the gene encoding Smad4 located on chromosome 18q, has been reported in 55% of pancreatic ductal adenocarcinomas.¹⁶ Loss of Smad4 may lead to upregulation of the retinoblastoma pathway and consequently progression from G₁ to S phase of the cell cycle and hence increased cellular proliferation.

In an attempt to characterise the molecular pathology of IPMT and further define its natural history, we have examined expression of the cell cycle regulatory genes p16^{INK4A}, p21^{CIP1},

Table 3 IPMT: proportions of lesions exhibiting abnormalities in protein expression

	p53 accumulation	Cyclin D1 overexpression	p16 ^{INK4A} loss**	p27 ^{KIP1} low expression	p21 ^{CIP1} low expression	pRb loss	Smad 4 loss*
Adenoma/borderline IPMT	3/10 (30%)	4/10 (40%)	1/10 (10%)	3/10 (33%)	2/10 (20%)	0/6 (0%)	0/10 (0%)
IPMC	5/8 (63%)	5/8 (63%)	8/8 (100%)	0/8 (0%)	5/8 (63%)	0/8 (0%)	3/8 (38%)
Invasive carcinoma	3/4 (75%)	3/4 (75%)	3/4 (75%)	2/4 (50%)	2/4 (50%)	0/4 (0%)	3/4 (75%)

IPMT, intraductal papillary mucinous tumour; IPMC, intraductal papillary mucinous carcinoma.
Statistically significant difference between adenoma/borderline IPMT and IPMC: * $p < 0.03$, ** $p < 0.0001$.

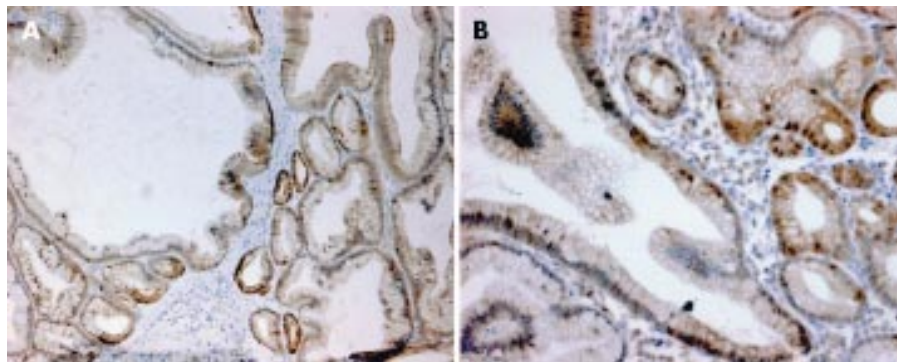

Figure 1 (A) p16^{INK4A} protein expression in a borderline intraductal papillary mucinous tumour (magnification approximately $\times 100$). (B) Magnified view of a different region of the same section as (A) (magnification approximately $\times 200$). Note stromal cell nuclear staining.

p27^{KIP1}, cyclin D1, p53, pRb, and the cell signalling molecule Smad4 in a series of 18 patients with IPMT.

METHODS

Tissue

Archival formalin fixed paraffin embedded tissue was collected from Westmead Hospital, Royal North Shore Hospital, St Vincent's Hospital Campus, Royal Prince Alfred Hospital, and Concord Repatriation General Hospital, Sydney, Australia, from 18 patients with IPMT whose pancreata were resected between 1990 and February 2000. Ethical clearance was obtained from the participating institutions. Haematoxylin and eosin sections were examined and the IPMT were graded according to current WHO criteria by two of the pathologists (SAB and JGK). Tissue blocks that contained IPMT were selected for the study. Clinical information including presenting symptoms, ERCP appearances, and macroscopic pathology descriptions were collected retrospectively from patient records. Outcome data (survival and status of disease) were obtained by contacting the treating physician.

Immunohistochemistry

Haematoxylin and eosin staining and immunohistochemistry were performed on 4 μ m serial sections of paraffin embedded formalin fixed tissue. For immunohistochemistry, sections were deparaffinised in xylene and rehydrated through a series of alcohols. Antigen retrieval was achieved by microwave heating in citrate buffer at pH 6.0. Endogenous peroxidase activity was quenched in 3% hydrogen peroxide in methanol and non-specific binding of secondary antibody blocked by incubation with normal horse serum. Individual sections were incubated with mouse monoclonal antibodies to either p21^{CIP1} (clone 70; Transduction Laboratories, Lexington, Kentucky, USA), p27^{KIP1} (clone 57; Transduction Laboratories), p53 (clone DO-7; Dako Corporation, Carpinteria, California, USA), p16^{INK4A} (clone ZJ11; NeoMarkers, Fremont, California, USA), cyclin D1 (clone DCS-6; Novocastra, Newcastle upon Tyne, UK), pRb (clone G3-245; Pharmingen, San Diego, California, USA), or Smad4 (clone B-8; Santa Cruz, Santa Cruz, California, USA). A streptavidin-biotin peroxidase detection

system was used in accordance with the manufacturer's instructions (Vectastain Elite Kit; Vector Laboratories, Inc., Burlingame, California, USA) and then developed using 3,3'-diaminobenzidine as substrate. Sections were counterstained with haematoxylin and light green. Formalin fixed paraffin embedded cell lines, where the status of the genes examined had been determined by other authors, were used as positive and negative controls (table 1).

Analysis

For each patient 2–5 separate samples of the lesion were examined. Staining was independently assessed by two observers (SAB and JGK) and scored as a percentage of nuclei staining positive within each tumour. Cytoplasmic staining was also assessed for Smad4. Scoring was performed by examining the full section for assessment of staining adequacy, then counting 500 nuclei/cells per lesion from representative high power fields, and expressing the result as a percentage. The criteria to achieve a positive score for each of the antigens studied were based on published criteria: pRb, a homogeneous pattern with >10% of nuclei staining positive; p53, a homogeneous staining pattern with >10% demonstrating nuclear p53 protein accumulation²⁴; cyclin D1 was recorded as overexpressed when a homogeneous staining pattern with >5% of nuclei staining was observed²⁵; p27^{KIP1}, a homogeneous staining pattern with >50% of nuclei staining²⁶; p16^{INK4A} was only scored as absent when no nuclei were observed to stain in the IPMT or invasive carcinoma in the presence of islet cell and stromal cell nuclear positivity²⁷; and Smad4 was scored as absent when <5% cytoplasmic or nuclear staining was evident. Immunohistochemical detection of Smad4 with this antibody is reported to be accurate in determining *DPC4* gene status with high sensitivity and specificity.²⁸ For p21^{CIP1}, a homogeneous staining pattern with >50% of nuclei staining was designated as normal expression as there are no established conventions for p21^{CIP1} scoring and this molecule has similar functional attributes to p27^{KIP1}. This cut off provided the greatest differential between adenoma/borderline IPMT and IPMC. Any discrepancies between the two observers were resolved by conference using a multiviewer microscope.

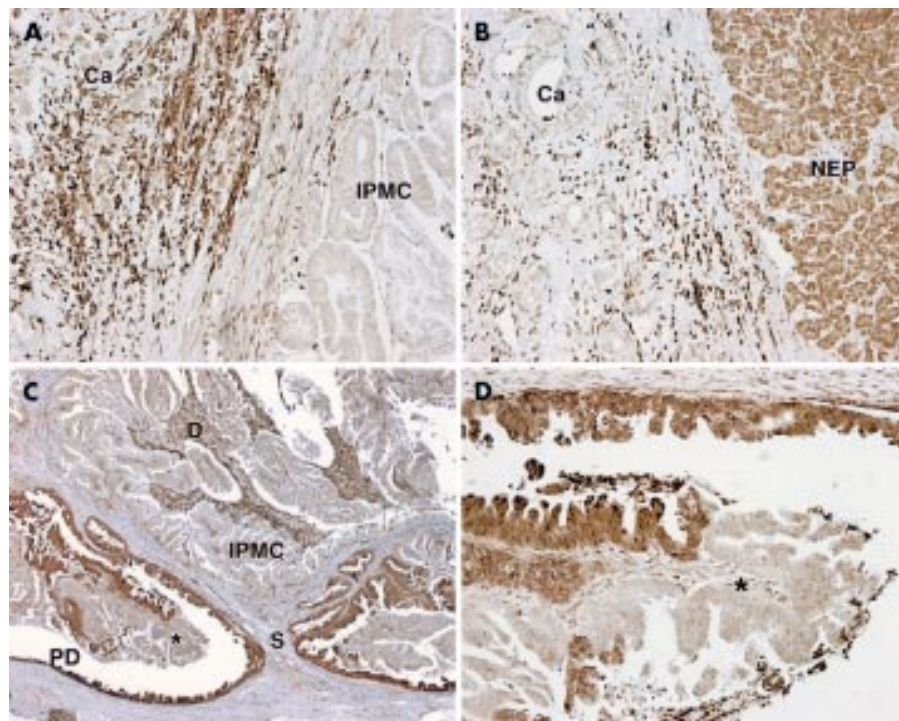

Figure 2 (A) Loss of Smad4 protein expression in intraductal papillary mucinous carcinoma (IPMC) and invasive carcinoma (Ca) (magnification approximately $\times 100$). Note stromal cell positive staining. (B) Loss of Smad4 protein expression in invasive carcinoma (Ca) with adjacent exocrine pancreas expressing Smad4 (magnification approximately $\times 100$) (NEP, normal exocrine pancreas). (C) Abrupt loss of Smad4 protein expression from the walls of the main pancreatic duct to the IPMC. Macroscopically the IPMC filled and distended the main pancreatic duct (magnification approximately $\times 25$) (PD, main pancreatic duct; S, stalk of IPMC; D, debris). (D) Magnified view of (C) demonstrating abrupt loss of Smad4 protein expression with no visible alteration in cellular appearance (magnification approximately $\times 200$) (*location marker for comparison with (C)).

Statistical evaluation of differences in proportions between groups of IPMT was performed using χ^2 analysis and Fisher's exact test with Statview 4.5 Software (Abacus Systems, Berkeley, California, USA). A p value of <0.05 was accepted as statistically significant.

RESULTS

Clinical and pathological data

The 18 IPMT were divided into two groups based on their nuclear atypia/degree of dysplasia, as defined by WHO criteria: IPMC (*carcinoma in situ*) was diagnosed in eight patients, four of whom had concomitant invasive carcinoma, and adenoma/borderline IPMT (*mild/moderate dysplasia*) in 10 patients (one adenoma and nine borderline lesions). Demographic and histopathological details of each patient are summarised in table 2. All patients had pancreatic resections for their lesions (17 Whipple pancreaticoduodenectomy, one total pancreatectomy).

The majority of tumours (16/18) formed a discrete lesion but all were associated with diffuse ductal changes of variable extent. Only two patients had true diffuse disease of the duct system without evidence of a significant focal lesion. Microscopically, only a mild degree of heterogeneity was seen, with less than 10% of any IPMT demonstrating a different level of dysplasia. No differential immunohistochemical staining was seen in those instances. The histological appearance of the surrounding ducts did not always reflect that of the IPMT but resembled ductal premalignant lesions described in the proposed progression model for pancreatic ductal adenocarcinoma.²⁹ These ductal lesions were predominantly less dysplastic than the associated IPMT but they occasionally demonstrated more severe atypia than that seen in the IPMT. There was no association between location within the ductal system of the pancreas (main duct tumours versus branch

duct tumours), the degree of IPMT dysplasia, or survival (data not shown). Of the four associated invasive ductal adenocarcinomas in the cohort, three had the usual tubular pattern and one corresponded to the mucinous non-cystic variant.

Mean age for the 18 patients was 65 years (range 47–80). Overall median follow up was 21 months (range 4–78). The majority were males (72%). At last follow up, three patients had died within 21 months (all of whom had associated invasive carcinoma), one of whom had negative resection margins. The fourth patient with invasive carcinoma had evidence of recurrent disease at 10 months after resection. Three of the remaining patients with IPMT and no invasive carcinoma had intraductal tumour involving the resection margin of the pancreas. Two are alive with no evidence of disease after 40 months and one was lost to follow up at 10 months.

Molecular pathology

Concordance was high between the scores of the two observers, with less than 10% variability. In all cases this difference did not affect the expression status with the cut offs used for positivity. A summary of the expression states of the cell cycle regulatory proteins and Smad4 is presented in table 3.

p16^{INK4A} protein expression

There was loss of p16^{INK4A} protein expression in 100% (8/8) of IPMC but only in 10% (1/10) of adenoma/borderline IPMT. This lesion was a borderline lesion (case No 10). The difference was independently significant ($p < 0.001$). p16^{INK4A} staining of islet cell, stromal cell, and duct cell nuclei served as internal positive controls. When p16^{INK4A} protein was detectable within the IPMT, $\geq 5\%$ of IPMT nuclei demonstrated positive staining (fig 1). Of note, one of the IPMC which demonstrated no staining in the intraductal component showed intense p16^{INK4A} expression within the associated invasive adenocarcinoma.

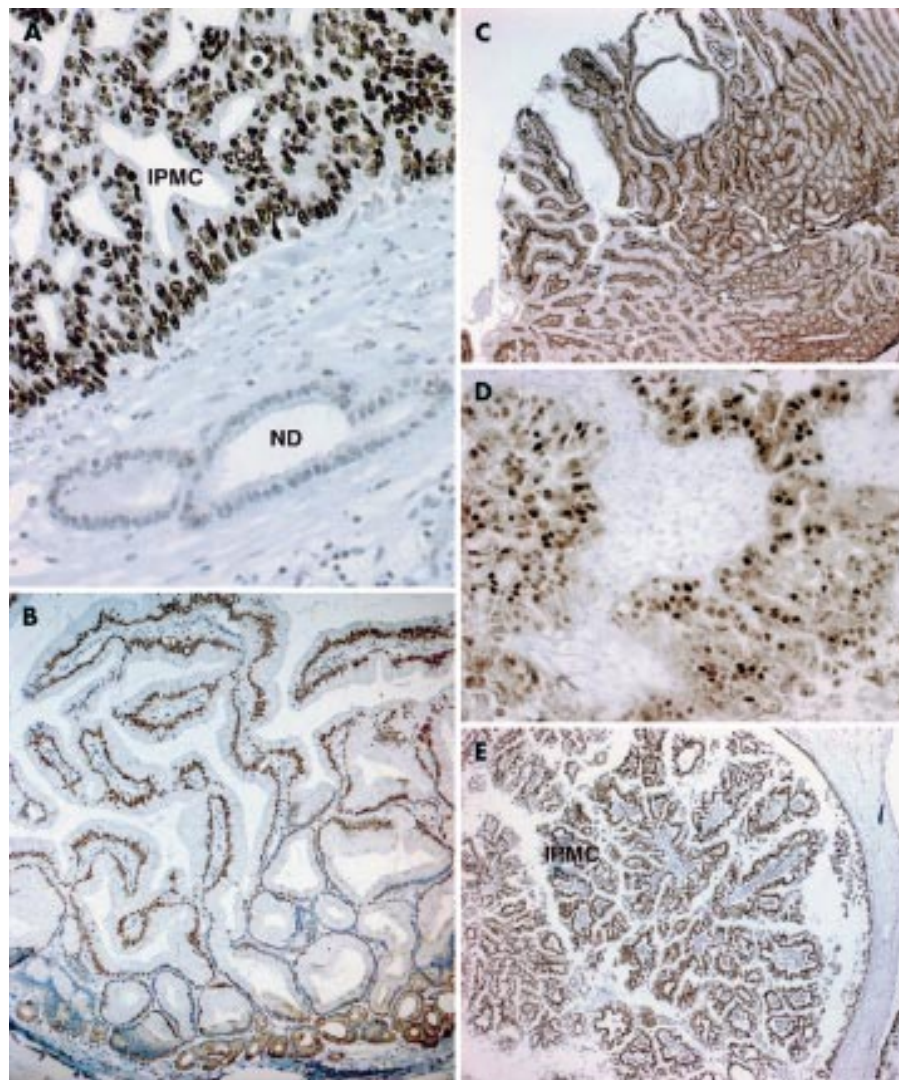

Figure 3 (A) p53 protein overexpression in intraductal papillary mucinous carcinoma (IPMC) with adjacent normal ducts (magnification approximately $\times 400$) (ND, normal pancreatic duct). (B) p21^{CIP1} protein expression in borderline intraductal papillary mucinous tumour (IPMT). Note differential staining between the bases and tips of the papillae (magnification approximately $\times 100$) (Base, base of papillae of IPMT). (C) p27^{KIP1} protein expression in borderline IPMT (magnification approximately $\times 25$). (D) Cyclin D1 overexpression in IPMC (magnification approximately $\times 400$). Note the negative stroma providing an internal negative control. (E) Retinoblastoma protein expression in IPMC (magnification approximately $\times 25$).

The remaining three invasive cancers showed loss of p16^{INK4A} expression, as demonstrated in their associated IPMC.

Smad4 protein expression

Smad4 expression was seen in all normal cells of the pancreas, including islet cells, acinar cells, stromal cells, and duct cells (fig 2B). Smad4 was either expressed in all cells of the lesion or lost altogether with no detectable expression in either the cytoplasm or nucleus. The cytoplasm stained intensely in all cells that were positive and nuclear staining was also seen in more than 80% of all Smad4 positive cells. All 10 adenoma/borderline IPMT expressed Smad4 while 3/8 (38%) IPMC lost Smad4 expression (fig 2A); these three cases all had associated invasive carcinoma. Smad4 expression of the invasive cancers was identical to expression within the intraductal component of the IPMC of all four cases. All three tubular invasive carcinomas lost Smad4 expression whereas the single mucinous non-cystic invasive carcinoma retained expression of Smad4. In two cases where the IPMC was sectioned at its base there was an abrupt loss of expression from the epithelial lining of the duct, which itself demonstrated severe dysplasia, to the IPMC which filled the lumen of the duct (fig 2C, 2D).

Loss of Smad4 significantly differentiated IPMC from adenoma/borderline IPMT ($p < 0.03$), and to a greater degree the presence of invasive cancer ($p < 0.001$). Loss of Smad4 expression was only seen in those IPMC where there was associated invasive carcinoma.

p53 protein expression

Homogeneous p53 protein accumulation was present in a greater but not statistically significant proportion of IPMC (63%) versus adenoma/borderline IPMT (30%) (fig 3A) ($p < 0.07$). Staining of papillae was not uniform for p53. Staining at the bases of the papillae was greater in terms of both the number of positive cells as well as the intensity of the staining compared with cells at the tips of the papillae. This was the reverse of the pattern seen for p21^{CIP1} expression where nuclei of epithelial cells at the tips of the papillae stained in greater numbers and intensity than at the bases (fig 3B). In all cases of invasive carcinoma, expression status reflected that of the intraductal component of the IPMC.

p21^{CIP1}/p27^{KIP1} protein expression

p21^{CIP1} was homogeneously expressed in greater than 50% of nuclei in 8/10 adenoma/borderline IPMT (80%) but only in 3/8

Table 4 Comparison of allelic loss data from Fujii and colleagues¹⁴ with protein expression data in this study

Study	Adenoma/borderline IPMT (n (%))	IPMC (n (%))
p16		
9p Allelic loss (Fujii <i>et al</i>)	1/4 (25%)	7/9 (78%)
Loss of p16 expression (Biankin <i>et al</i>)	1/10 (10%)	8/8 (100%)
p53		
17p Allelic loss (Fujii <i>et al</i>)	1/4 (25%)	4/9 (44%)
Accumulation of p53 protein (Biankin <i>et al</i>)	3/10 (30%)	5/8 (63%)
DPC-4		
18q Allelic loss (Fujii <i>et al</i>)	1/4 (25%)	4/9 (44%)
Loss of Smad4 expression (Biankin <i>et al</i>)	0/10 (0%)	3/8 (38%)

(12%) IPMC ($p < 0.06$). Low p27^{KIP1} expression (<50% of nuclei) was observed in 3/10 adenoma/borderline IPMT (30%) versus 0/8 IPMC ($p < 0.09$). Of the four IPMC with invasive carcinoma, all had low expression of p21^{CIP1} within the IPMC but in two of the four invasive carcinomas the expression level increased to positivity. Expression of p27^{KIP1} in all but three borderline IPMT was positive (>50%) (fig 3C); in one case (case No 3), low p27^{KIP1} expression was the only aberration of all proteins examined. In contrast with p21^{CIP1}, p27^{KIP1} expression decreased to less than 50% in two of the four invasive carcinomas from >50% expression in the IPMC. Positive nuclear staining for p21^{CIP1} in smooth muscle cells of blood vessels and duodenal epithelium, where present, served as internal positive controls. Significant cytoplasmic localisation of p27^{KIP1} staining was not seen.

Cyclin D1 expression

Cyclin D1 was expressed homogeneously in >5% of nuclei in 5/8 IPMC compared with 3/10 adenoma/borderline IPMT (fig 3D). This difference was not statistically significant ($p < 0.17$). In all cases of invasive carcinoma, the expression status reflected that of the coexistent intraductal component of the IPMC. Expression status did not correlate with coexistent invasive cancer or either p53, p16^{INK4A}, p21^{CIP1}, p27^{KIP1}, or Smad4 expression status (data not shown).

Retinoblastoma protein expression

pRb was homogeneously expressed, with greater than 80% of nuclei staining positively within all 18 IPMT (fig 3E) and the four associated invasive carcinomas. Acinar, islet, and stromal cells as well as duct cells also expressed pRb.

Cumulative analysis

Adenoma/borderline IPMT and IPMC

The prevalence of aberrations in protein expression examined in this study increased with increasing severity of dysplasia within the IPMT, as can be seen in table 2 which shows the aberrations of expression for each patient.

Loss of p16^{INK4A} alone was the strongest marker in differentiating adenoma/borderline IPMT from IPMC ($p < 0.001$). Loss of Smad4 expression also differentiated adenoma/borderline IPMT from IPMC ($p < 0.03$). Although p53 accumulation occurred in more cases of IPMC than adenoma/borderline IPMT the difference was not statistically significant ($p < 0.16$). The combination of loss of p16^{INK4A} and Smad4 expression was also statistically significant in differentiating adenoma/borderline IPMT from IPMC ($p < 0.03$) although not as strongly as p16^{INK4A} alone and no better than Smad4.

Invasive carcinoma with IPMT

Loss of Smad4 alone was the best marker for the presence of invasive carcinoma ($p < 0.01$). Loss of p16^{INK4A} expression in combination with loss of Smad4 expression also cosegregated

Progression model for pancreatic cancer

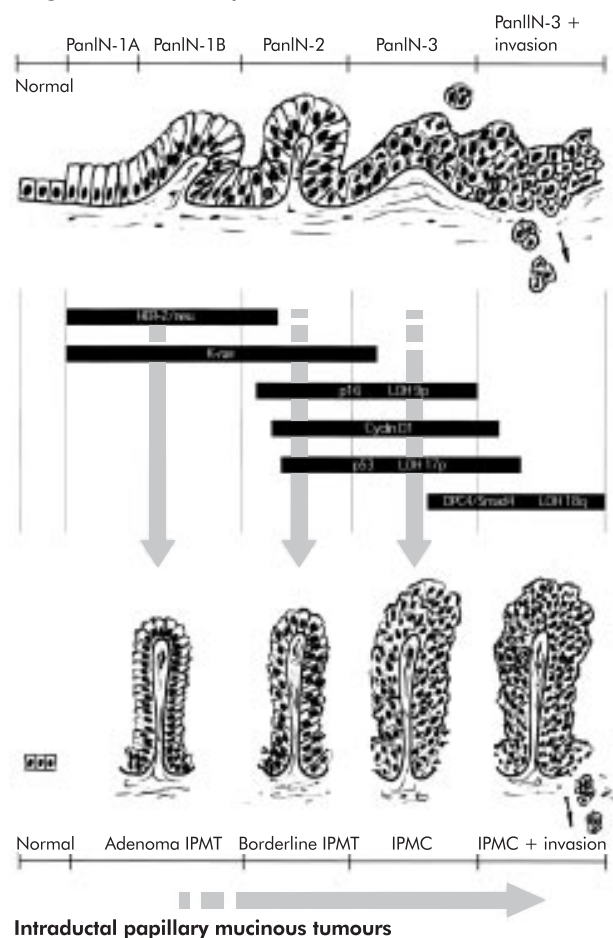

Figure 4 Schematic diagram representing genetic aberrations in common between pancreatic intraepithelial neoplasia (PanIN) in the current pancreatic cancer progression model and intraductal papillary mucinous tumours (IPMT). In the pancreatic cancer progression model, progression of normal ductal epithelium through PanIN to invasive cancer is shown from left to right (adapted from Hruban and colleagues²⁹ with permission, artwork by Jennifer L Parsons). In IPMT, progressive cellular atypia is shown from left to right, as defined by the WHO.⁶ Black bars denote temporal occurrence of aberrations in common for both PanIN lesions and IPMT. Grey arrows indicate potential paths of IPMT development. K-ras: activating mutations. HER-2/*neu*: overexpression. p16: loss of expression. p53: protein accumulation or mutation. Cyclin D1: overexpression. DPC4/Smad4: loss of expression. LOH: loss of heterozygosity. IPMC, intraductal papillary mucinous carcinoma (data from this study, references quoted in the text, and unpublished data).

with invasive carcinoma but was of no advantage over Smad4 alone ($p < 0.01$). Loss of p16^{INK4A} protein expression was also statistically significant ($p < 0.03$).

DISCUSSION

Sequential accumulation of aberrations in protein expression with increasing dysplasia demonstrates the potential importance of the retinoblastoma pathway, most notably p16^{INK4A}, in IPMT progression. The increase in the frequency of cyclin D1 overexpression and p53 accumulation from adenoma/borderline IPMT to IPMC, although not statistically significant, is also supportive of this hypothesis. It is possible that these latter changes represent earlier events in IPMT development than loss of p16^{INK4A} expression and were not elucidated here because our series contained only one adenoma IPMT. In contrast, loss of Smad4 expression was a later event and perhaps as a consequence was specific for the presence of invasive carcinoma. The proportions of genetic aberrations of p16^{INK4A}, cyclin D1, p53, and *DPC4*/Smad4 presented here approach those reported in large series of invasive ductal adenocarcinomas.^{16–19, 21} The relationship of p16^{INK4A}, p53, and *DPC4*/Smad4 to dysplasia within IPMT is similar to that reported in pancreatic ducts of the current pancreatic cancer progression model.²⁹ The similarities in incidence and timing of aberrations in the expression of p16^{INK4A}, p53, cyclin D1, and Smad4 suggest similarities in the development of pancreatic intraepithelial neoplasia (PanIN), pancreatic cancer, and IPMT.³⁰

Loss of p16^{INK4A} function is associated with alteration of the histological appearance of neoplastic pancreatic duct cells³¹ and is represented by the difference in p16^{INK4A} expression between IPMC and adenoma/borderline IPMT in this cohort. Allelic loss at chromosome 9p, the locus for INK4A, has also been reported at higher frequencies in IPMC than in less dysplastic IPMT.¹⁴ These results suggest that p16^{INK4A} loss is necessary but not sufficient to induce progression of non-invasive IPMC to invasive carcinoma. A satisfactory model for the regulation of p16^{INK4A} expression in pancreatic cancer has yet to be formulated and this is evident in one case where although expression of p16^{INK4A} was absent in the non-invasive IPMC it was expressed in the associated invasive cancer. A possible explanation is that p16^{INK4A} was inactivated by promoter methylation within the intraductal component but then reactivated in the invasive cancer where the replication rate of the cells is likely to be greater. It is also possible that the invasive tumour arose from tissue not of IPMT origin. Given that invasive ductal adenocarcinomas of the pancreas are known to lose p16^{INK4A} expression in more than 90% of cases, and that the loss of p16^{INK4A} most likely occurs in preinvasive stages of tumour development,²⁷ the findings of this study suggest that loss of p16^{INK4A} may play a significant role in IPMT progression to invasive carcinoma. Expression of pRb was equivalent in all IPMT within our cohort. Aberrant p16^{INK4A} expression has been reported to be related to the pRb status in other cancers³² but the proportion of phosphorylated pRb was not assessed in this cohort. It is also interesting to note that all three invasive carcinomas with a tubular pattern demonstrated aberrant expression of p53, p16^{INK4A}, Smad4, cyclin D1, and p21^{CIP1} but the single mucinous non-cystic type carcinoma only showed aberrations in p16^{INK4A} and p21^{CIP1} expression (table 2).

In spite of the potential limitation of the size of the cohort, there was a highly significant difference in gene expression, particularly of p16^{INK4A}, between IPMC and adenoma/borderline IPMT. As published series of IPMT are composed of relatively small numbers, we have compared the results of another significant series by Fujii and colleagues¹⁴ with our own data. Fujii *et al* identified significant allelic losses in IPMT which were also more common in IPMC than adenoma/borderline IPMT. If we assume that allelic loss on chromosomes 9p, 17p, and 18q corresponds to loss of functional

p16^{INK4A}, p53, and *DPC4*/Smad4, respectively, then these results parallel those of our study (table 4).

The current pancreatic ductal adenocarcinoma progression model (fig 4) defines progression from normal cuboidal epithelium, to flat hyperplasia (columnar cells with some crowding), to ductal papillary hyperplasia (increased crowding of columnar cells with papillary projections containing a stromal core). These early changes are termed PanIN-1A and PanIN-1B. The next stage in the progression model known as PanIN-2 (ductal papillary hyperplasia with atypia) is characterised by similar architectural characteristics as PanIN-1B but with mild to moderate nuclear atypia (nuclear stratification, some pleomorphism, occasional mitoses, and prominent nucleoli). All three lesions may have varying degrees of mucinous cell hypertrophy. PanIN-3 or atypical ductal hyperplasia demonstrates severe atypia and has in the past been termed *carcinoma in situ*, and is the final preinvasive stage.²⁹ Accumulation of aberrations in protein expression presented in this study demonstrate remarkable similarities to the findings in the above progression model when the cytological appearances of IPMT are correlated with PanIN lesions (fig 4).

In contrast with colorectal cancer where most invasive carcinomas develop from adenomatous polyps rather than flat adenomas, pancreatic ductal adenocarcinomas appear to develop predominantly from non-polypoid duct lesions (PanIN) with a small proportion developing via a polypoid lesion. In addition, invasive ductal adenocarcinoma in association with IPMT is more commonly of the mucinous non-cystic (colloid) type (65%) with only 35% being of the tubular type, which constitute over 95% of invasive pancreatic carcinomas that are not associated with IPMT.¹ Three of four invasive carcinomas in our study were of the tubular type, all of which demonstrated loss of Smad4 expression, the mucinous non-cystic type maintaining Smad4 expression. In a recent publication by Iacobuzio-Donahue and colleagues,³³ 19/29 invasive carcinomas in association with IPMT were of the colloid (mucinous non-cystic) type, all of which demonstrated strong Smad4 expression by immunohistochemistry. Five of 10 tubular carcinomas also stained strongly for Smad4 (similar to the 55% reported incidence of loss of Smad4 expression in non-IPMT associated pancreatic carcinoma by the same group¹⁶); one was negative, and the remaining four demonstrated only faint cytoplasmic positivity. Faint staining above background was not seen in our cohort. The significance of faint cytoplasmic immunohistochemical labelling with this antibody is not known and may not represent wild-type Smad4 expression.

CONCLUSION

This study reveals similarities in genetic aberrations between IPMT, especially those associated with invasive adenocarcinoma of the tubular type, and PanIN in the currently proposed progression model of pancreatic ductal adenocarcinoma. The progressive accumulation of these aberrations likely reflects the risk of invasive carcinoma. IPMT may represent a morphologically distinct premalignant lesion with similar potential for invasive malignancy as its equivalent PanIN counterparts.

ACKNOWLEDGEMENTS

This research was supported by grants from the National Health and Medical Research Council (NH & MRC) of Australia, the Cancer Council New South Wales and the RT Hall Trust. AVB was supported by the Sir Roy McCaughey Fellowship from the Royal Australasian College of Surgeons and the Di Boyd Cancer Research Award from the St Vincent's Clinic Foundation. Access to tissue was kindly facilitated by Professor Ross Smith and Dr Christopher Bambach (Royal North Shore Hospital), Dr Roy P Brancatisano, Dr Michael Hollands and Dr Arthur Richardson (Westmead Hospital), Dr Mark Richardson and Dr Betty Lin (Concord Repatriation General Hospital), and Dr David Storey (Royal Prince Alfred Hospital).

.....

Authors' affiliations

A V Biankin, Cancer Research Program, Garvan Institute of Medical Research, and Division of Surgery, St Vincent's Hospital, Darlinghurst, NSW 2010 Australia

S A Biankin, J G Kench, Institute of Clinical Pathology and Medical Research, Westmead Hospital, Westmead, NSW 2140, Australia

A L Morey, Department of Anatomical Pathology, St Vincent's Hospital Campus, Darlinghurst, NSW 2010, Australia

C-S Lee, Department of Anatomical Pathology, Royal Prince Alfred Hospital, and Department of Pathology, University of Sydney, Camperdown, NSW 2050, Australia

D R Head, S M Henshall, R L Sutherland, Cancer Research Program, Garvan Institute of Medical Research, St Vincent's Hospital Campus, Darlinghurst, NSW 2010, Australia

R P Eckstein, Department of Anatomical Pathology, Royal North Shore Hospital, St Leonards, NSW 2065, Australia

T B Hugh, Division of Surgery, St Vincent's Hospital Campus, Darlinghurst, NSW 2010, Australia

REFERENCES

- 1 **Solcia E**, Capella C, Kloppel G. *Tumours of the pancreas*. Bethesda: Armed Forces Institute of Pathology, 1997.
- 2 **Kloppel G**. Clinicopathologic view of intraductal papillary-mucinous tumor of the pancreas. *Hepatogastroenterology* 1998;**45**:1981-5.
- 3 **Fukukura Y**, Fujiyoshi F, Sasaki M, et al. Intraductal papillary mucinous tumors of the pancreas: thin-section helical CT findings. *Am J Roentgenol* 2000;**174**:441-7.
- 4 **Fukukura Y**, Fujiyoshi F, Sasaki M, et al. HASTE MR cholangiopancreatography in the evaluation of intraductal papillary-mucinous tumors of the pancreas. *J Comput Assist Tomogr* 1999;**23**:301-5.
- 5 **Procacci C**, Megibow A, Carbognin G, et al. Intraductal papillary mucinous tumour of the pancreas: a pictorial essay. *Radiographics* 1999;**19**:1447-63.
- 6 **Kloppel G**, Solcia E, Longnecker DS, et al. *Histological typing of tumours of the exocrine pancreas*, 2nd edn. Berlin: Springer, 1996.
- 7 **Sho M**, Nakajima Y, Kanehiro H, et al. Pattern of recurrence after resection for intraductal papillary mucinous tumors of the pancreas. *World J Surg* 1998;**22**:874-8.
- 8 **Traverso LW**, Peralta EA, Ryan JA Jr, et al. Intraductal neoplasms of the pancreas. *Am J Surg* 1998;**175**:426-32.
- 9 **Kobari M**, Egawa S, Shibuya K, et al. Intraductal papillary mucinous tumors of the pancreas comprise 2 clinical subtypes: differences in clinical characteristics and surgical management. *Arch Surg* 1999;**134**:1131-6.
- 10 **Nakagohri T**, Kenmochi T, Kainuma O, et al. Intraductal papillary mucinous tumors of the pancreas. *Am J Surg* 1999;**178**:344-7.
- 11 **Satoh K**, Shimosegawa T, Moriizumi S, et al. K-ras mutation and p53 protein accumulation in intraductal mucin-hypersecreting neoplasms of the pancreas. *Pancreas* 1996;**12**:362-8.
- 12 **Kench JG**, Eckstein RP, Smith RC. Intraductal papillary-mucinous neoplasm of the pancreas: a report of five cases with immunohistochemical findings. *Pathology* 1997;**29**:7-11.
- 13 **Terada T**, Ohta T, Nakanuma Y. Expression of oncogene products, anti-oncogene products and oncofetal antigens in intraductal papillary-mucinous neoplasm of the pancreas. *Histopathology* 1996;**29**:355-61.
- 14 **Fujii H**, Inagaki M, Kasai S, et al. Genetic progression and heterogeneity in intraductal papillary-mucinous neoplasms of the pancreas. *Am J Pathol* 1997;**151**:1447-54.
- 15 **Sherr CJ**. Cancer cell cycles. *Science* 1996;**274**:1672-7.
- 16 **Rozenblum E**, Schutte M, Goggins M, et al. Tumor-suppressive pathways in pancreatic carcinoma. *Cancer Res* 1997;**57**:1731-4.
- 17 **Liggett WH**, Sidransky D. Role of the p16 tumour suppressor gene in cancer. *J Clin Oncol* 1998;**16**:1197-203.
- 18 **Hruban RH**, Yeo CJ, Kern SE. Pancreatic cancer. In: Vogelstein B, Kinzler KW, eds. *The genetic basis of human cancer*. New York: McGraw-Hill, 1996:603-13.
- 19 **Schutte M**, Hruban RH, Geradts J, et al. Abrogation of the Rb/p16 tumor-suppressive pathway in virtually all pancreatic carcinomas. *Cancer Res* 1997;**57**:3126-30.
- 20 **Kirsch DG**, Kastan MB. Tumour-suppressor p53: implications for tumour development and prognosis. *J Clin Oncol* 1998;**16**:3158-68.
- 21 **Gansauge S**, Gansauge F, Ramadan M, et al. Overexpression of cyclin D1 in human pancreatic carcinoma is associated with poor prognosis. *Cancer Res* 1997;**57**:1634-7.
- 22 **Piek E**, Heldin CH, Ten Dijke P. Specificity, diversity and regulation in TGF-beta superfamily signaling. *FASEB J* 1999;**13**:2105-24.
- 23 **Grau AM**, Zhang L, Wang W, et al. Induction of p21^{waf1} expression and growth inhibition by transforming growth factor beta involve the tumor suppressor gene DPC4 in human pancreatic adenocarcinoma cells. *Cancer Res* 1997;**57**:3929-34.
- 24 **Bova RJ**, Quinn DI, Nankervis JS, et al. Cyclin D1 and p16^{INK4A} expression predict reduced survival in carcinoma of the anterior tongue. *Clin Cancer Res* 1999;**5**:2810-9.
- 25 **Alle KM**, Henshall SM, Field AS, et al. Cyclin D1 protein is overexpressed in hyperplasia and intraductal carcinoma of the breast. *Clin Cancer Res* 1998;**4**:847-54.
- 26 **Palmqvist R**, Stenling R, Oberg A, et al. Prognostic significance of p27^{Kip1} expression in colorectal cancer: a clinico-pathological characterization. *J Pathol* 1999;**188**:18-23.
- 27 **Wilentz RE**, Geradts J, Maynard R, et al. Inactivation of the p16 (INK4A) tumour-suppressor gene in pancreatic duct lesions: loss of intranuclear expression. *Cancer Res* 1998;**58**:4740-4.
- 28 **Wilentz RE**, Su GH, Le Dai J, et al. Immunohistochemical labeling for Dpc4 mirrors genetic status in pancreatic adenocarcinomas: a new marker of DPC4 inactivation. *Am J Pathol* 2000;**156**:37-43.
- 29 **Hruban RH**, Wilentz RE, Kern SE. Genetic progression in the pancreatic ducts. *Am J Pathol* 2000;**156**:1821-5.
- 30 **Biankin AV**, Kench JG, Morey AL, et al. Overexpression of p21^{waf1/cip1} is an early event in the development of pancreatic intraepithelial neoplasia. *Cancer Res* 2001;**61**:8830-7.
- 31 **Hu Y**, Watanabe H, Ohtsubo K, et al. Frequent loss of p16 expression and its correlation with clinicopathological parameters in pancreatic carcinoma. *Clin Cancer Res* 1997;**3**:1473-7.
- 32 **Ruas M**, Peters G. The p16^{INK4A/CDKN2A} tumor suppressor and its relatives. *Biochim Biophys Acta* 1998;**1378**:F115-77.
- 33 **Iacobuzio-Donahue CA**, Klimstra DS, Adsay NV, et al. Dpc-4 protein is expressed in virtually all intraductal papillary mucinous neoplasms of the pancreas. *Am J Pathol* 2000;**157**:755-61.
- 34 **Carroll AG**, Voeller HJ, Sugars L, et al. p53 oncogene mutations in three human prostate cancer cell lines. *Prostate* 1993;**23**:123-34.
- 35 **Sutherland RL**, Watts CKW, Lee CSL, et al. Breast Cancer. In: Masters JRW, Palsson B, eds. *Human cell culture, vol. II*. UK: Kluwer Academic Publishers, 1999:79-106.
- 36 **Sweeney KJ**, Swarbrick A, Sutherland RL, et al. Lack of relationship between CDK activity and G₁ cyclin expression in breast cancer cells. *Oncogene* 1998;**16**:2865-78.
- 37 **Pardali K**, Kurisaki A, Moren A, et al. Role of Smad proteins and transcription factor Sp1 in p21^{waf1/cip1} regulation by transforming growth factor-beta. *J Biol Chem* 2000;**275**:29244-56.